

《单词百科:undifferentiated是什么意思?undifferentiated怎么发音?undifferentiated的解释和用法》

英语单词undifferentiated是什么意思?undifferentiated怎么读?undifferentiated怎么发音?美加网为您整理了undifferentiated的解释、用法、例句、词组等相关学习资料。下面跟小编一起来看看吧！



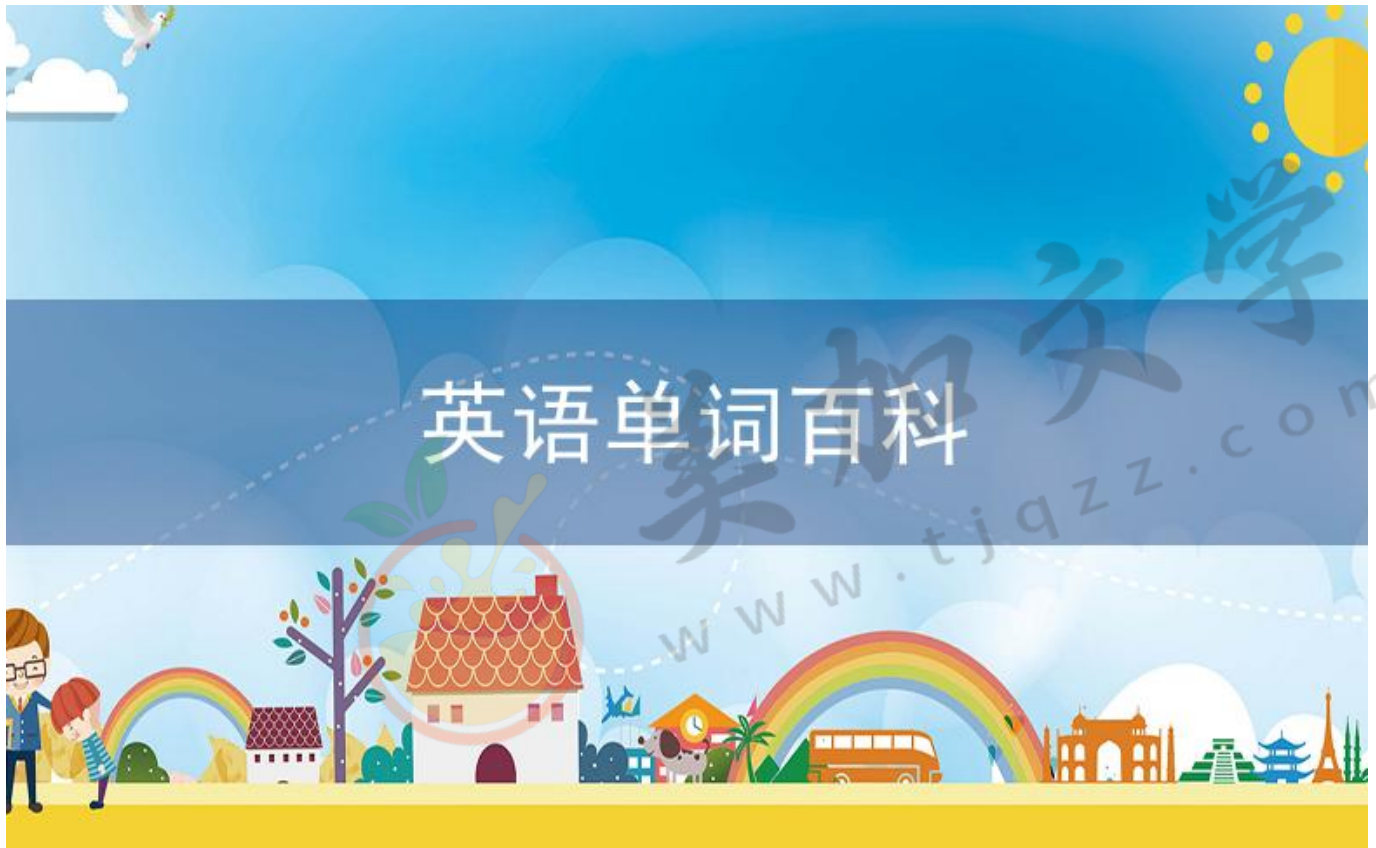

undifferentiated怎么读

undifferentiated的读音:[nd f ren ie t d]

undifferentiated的意思

1、adj.无差别的，一致的，未分化的；

undifferentiated的相关词组

1、undifferentiated marketing 无差异行销；



undifferentiated的近义词

- 1、homogeneous adj.同性质的，同类的;由相同（或同类型）事物（或人）组成的;均匀的;[数]齐性的，齐次的;
- 2、identical adj.同一的;完全同样的，相同的;恒等的;同卵的;
- 3、indistinguishable adj.难区分的，不能分辨的;不易察觉的;无特征的;
- 4、interchangeable adj.可交换的;可交替的;可互换的;
- 5、uniform n.制服;校服;

undifferentiated的反义词

- 1、differentiated v.区分，区别，辨别(differentiate的过去式和过去分词);区别对待;表明...间的差别，构成...间差别的特征;

undifferentiated的双语例句

- 1、Worst of all, PDF is an undifferentiated blob of content that's hard to navigate.

所以, PDF与那些难以控制的垃圾内容相比没什么区别.

- 2、The sexually undifferentiated tissue in an embryo that becomes the penis or clitoris.

交接器'. '原'. ' '. '基'. ' '胚胎中无差别的性组织,它会成长为阴茎或阴蒂.

- 3、The sexually undifferentiated tissue in an embryo that becomes penis or clitoris.

交接器原基胚胎中无差别的性组织,它会成长为阴茎或'. '阴蒂'. ' '.

- 4、Callus 1 . A mass of undifferentiated parenchyma.

一团未分化的薄壁组织.

- 5、Undifferentiated carcinomas with osteoclastic-like giant cells carry a similar prognosis to ductal adenocarcinoma.

伴有破骨细胞样巨细胞的未分化癌与导管腺癌有相似的预后.

- 6、Eskimos are at increased risk for undifferentiated lymphoepithelial carcinoma.

爱斯基摩人未分化的淋巴上皮癌风险高.

7、Following involuntary hospitalizations , Sister 1 was diagnosed with schizophrenia, chronic undifferentiated type.

继非自愿住院, 妹妹一被诊断患有精神分裂症, 慢性未分化型.

8、Squamous cell carcinoma was dominant , followed by undifferentiated cell carcinoma, olfactory neuroblastoma and malignant lymphoma.

病理以鳞状上皮癌居多,其次依序为分化癌、嗅觉神经母细胞癌、恶性淋巴瘤等.

9、Objective : To investigate the clinicopathologic features of undifferentiated small cell carcinoma of esophagus.

目的: 探讨食管原发性未分化小细胞癌临床病理特点.

10、a view of society as an undifferentiated whole

认为社会是一个统一整体的观点

11、Objective To analyse the prognostic factor and investigate the treatment mode for undifferentiated cervical carcinoma.

目的探讨子宫颈低分化癌预后的影响因素及治疗方法.

12、Pathologic study revealed a cystic nephroma with foci of primitive, mesenchymal, undifferentiated, embryonal type sarcoma.

病理上显示为一囊肿性肾细胞瘤合并局部呈现原生间质性, 未分化的, 胚胎性的肉瘤变化.

13、Colonial officials tended to see Indian society as an undifferentiated whole.

殖民地官员往往把印度社会看成一个统一整体。

14、We realize that they are all fused in an undifferentiated continuum.

我们发现它们在一个无差别的连续统中溶合。

15、shows aimed at large undifferentiated groups of people

针对不加以细分的大众的节目

16、The strong positive expression of BMP was observed in the undifferentiated mesenchymal cell early after treatment.

在骨愈合早期,阳性着色明显,未分化间充质细胞阳性率较高,而在改建期阳性着色下降.

17、an undifferentiated target audience

不分类的目标观众

以上是美加网为您整理的undifferentiated怎么读的相关信息，希望对大家有一定的帮助。查看更多关于undifferentiated的用法、undifferentiated的释义、undifferentiated的相关详情请点击：<https://dict.tjqzz.com/undifferentiated>

